

Histopathological and Pathomorphological Effects of Mercuric Chloride on the Gills of Persian Sturgeon, *Acipenser persicus*, Fry

Zahra Khoshnood, Saber Khodabandeh*, Mohsen Shahryari Moghaddam and Saeedeh Mosafer Khorjestan

Department of Marine Biology, Faculty of Marine Sciences, Tarbiat Modares University, Noor, Mazandaran, Iran.

Received: 14 September 2010 / Accepted: 14 November 2010 / Published Online: 20 February 2011

Abstract Histopathological and pathomorphological effects of 15 ppb mercuric chloride on Persian sturgeon, *Acipenser persicus*, were investigated using histological and electron microscopy observations. Light microscopy showed that the gill epithelial hypertrophy, wrinkling and hyperplasia in lamellar epithelia and lamellae fusion occurred after 48 h of exposure. Gill epithelia also showed occasional necrosis, which had almost been completed and blood emerged from the capillaries. However, occasional necrosis in some regions of the filament, both with blood emerging and with no bleeding, was observed by using electron microscopy. These injuries were well observed in inter-lamellar regions of the filament and also wrinkling of the lamellar epithelium. Ultrastructural observations showed some cellular disorders in gill epithelium of the Persian sturgeon, *A. persicus*, fry. In addition, increase in apical vesicles of the chloride cells and necrosis in apical surfaces of some chloride cells, hypertrophy and necrosis of the chloride cells' mitochondrion and endoplasmic reticulum also were some of the other cellular disorders observed through transmission electron microscopy. In conclusion, the gills of *A. persicus* fry were sensitive to low concentrations of inorganic mercury (HgCl_2).

Key words: *Acipenser persicus*, Fish, Gill, Histopathology, Mercuric chloride, Pathomorphology

1 INTRODUCTION

Heavy metals are introduced into the marine environment in a number of ways. They may be deposited in the sea 'naturally' as a consequence of erosion from ore-bearing rock, windblown dust, volcanic activity and forest fires. Increasingly, however, they are introduced via contaminated rivers, marine outfalls and through the deliberate dumping of wastes in coastal waters (Schindler, 1991; Agusa *et al.*, 1994).

Mercury pollution in aquatic ecosystems has received a great deal of attention since the discovery of mercury as the cause of Minamata disease in Japan in the 1950s (Allen *et al.*, 1988). The fate of mercury in the environment

depends on the chemical form of mercury released and the environmental conditions. Elemental mercury, inorganic mercury and methyl-mercury are the three most important forms of mercury in natural aquatic environments. Most mercury is released into the environment as inorganic mercury, which is primarily bound to particulates and organic substances and might not be available for direct uptake by aquatic organisms (Beckvar *et al.*, 1996).

Toxicity is influenced by the form of mercury, environmental media, environmental conditions, sensitivity or tolerance of the organism, and its life history stage. Inorganic mercury is less acutely toxic to aquatic

* Corresponding author: S. Khodabandeh, P.O. Box 46417-76489, Department of Marine Biology, Faculty of Marine Sciences, Tarbiat Modares University, Noor, Mazandaran, Iran. Tel: +98 122 625 3101. Fax: +98 122 625 34 99. E-mail: surp78@gmail.com



organisms than methyl-mercury, but the range in sensitivity among individual species for either compound is large. Toxicity was found to be greater at elevated temperatures, lower oxygen content, reduced salinities in marine environments, and in the presence of metals such as zinc and lead (Oliveira and Torres, 1995; Beckvar *et al.*, 1996).

Once in the aquatic ecosystem, part of the inorganic mercury can be microbiologically converted into methyl-mercury and taken up by aquatic organisms. Fish accumulate mercury directly from food and the surrounding water and can bio-concentrate large amounts of this metal (Rainbow, 1985).

The respiratory system provides the most extensive interface of a fish with water and is frequently the first system to be affected by dissolved pollutants (Heath, 1995).

Mercury causes strong toxicological effects on the cell membrane and many aspects of its toxic action have been attributed to its ability to cross the cell membrane and to disrupt cellular ion transport processes (Stinson and Mallatt, 1989). Many changes in water quality are rapidly reflected in fish gill structure, since this organ is continuously and directly exposed to the external environment (Tkatcheva *et al.*, 2004). Numerous types of gill damage have been documented in fish experimentally exposed to toxicants or in populations sampled from polluted environments (Alazemi *et al.*, 1996; Pawert *et al.*, 1998; Thophon *et al.*, 2003). Most of the gill histo-pathological changes are largely non-specific as confirmed by the occurrence of similar alterations under a wide range of toxicant-exposure conditions (Mallatt, 1985). Hyperplasia with lamellar fusion, telangiectasia, edema with epithelial lifting and desquamation, are typical lesions of gills in response to organochlorines, petroleum compounds, organophosphates, carbamates, herbicides and heavy metals (Alazemi *et al.*, 1996; GlobalTox, 1997; Jiraungkoorskul *et al.*, 2003; Thophon *et al.*, 2003; Dezfuli *et al.*, 2006; Giari *et al.*, 2007) and suggest an

impairment to the respiratory and osmoregulatory functioning of the gills.

Because of important functions of fish gills, such as respiration, acid-base balance, excretion, and osmoregulation, and because they are the most important organs for the uptake of inorganic mercury in fish (Allen *et al.*, 1988), they are considered very efficient indicators of water quality (Roncero *et al.*, 1990; Kirk and Lewis, 1993).

Histopathology is an important component of several measures of an organism's health and histo-pathological markers have been recommended for field application, more often as a generalized, non-specific response to several stressful stimuli (Teh *et al.*, 1999).

Persian sturgeon, *Acipenser persicus*, is one of the vulnerable species of Caspian Sea sturgeons. The adults live in the Caspian Sea (10–13 ppt) but spawning occurs in freshwater rivers (such as 'Sefid-rood', Iran); fry live in rivers for a couple of months and then they return back to the Caspian Sea. The Caspian Sea is an enclosed water body that is fed from several freshwater rivers, many of them carrying different land source pollutants, such as heavy metals. Although some investigation has been provided on the histopathological effects of inorganic mercury on teleost fish liver, kidney, gill, olfactory epithelium and spleen (Handy and Penrice, 1993; Skak and Baatrup, 1993; Oliveira Ribeiro *et al.*, 1996, 2002; Samson and Shenker, 2000), there is a paucity of information concerning the effects of water-borne pollutants on Caspian Sea sturgeon fry. The purpose of this work is to describe the acute histopathological effects of inorganic mercury from water on *Acipenser persicus* fry, using histopathological observations and electron microscopy (TEM and SEM).

2 MATERIALS AND METHODS

2.1 Fish and experiments

Acipenser persicus fry ($3\text{g} \pm 0.3$ and $3.30\text{--}8.12\text{ cm} \pm 0.5$), were obtained from Shahid Rajaei Hatchery (Sari, Iran) during June, 2006 and

adapted to experimental conditions (running dechlorinated tap water at 25°C (with a 12 h-D, 12 h-L photoperiod) for a minimum period of 15 days. The experiment began with the transfer of 60 fish to a 100-l aquarium containing 15 ppb HgCl₂ (Merck). Control fish were placed in another aquarium containing uncontaminated water and both groups were not fed during the experiment.

From each group, six samples were collected after 48 h, and their gills were dissociated and fixed for histological and ultrastructural examinations. Gill samples were fixed in Bouin's solution for 24 h, dehydrated in a graded series of ethanol, and embedded in Paraplast (Merck). Three-micrometer-thick sections were obtained and stained in hematoxylin/eosin for examination in light microscopy (Martoja and Martoja-Pierson, 1967; Khodabandeh *et al.*, 2005a; Khodabandeh *et al.*, 2008; Khodabandeh *et al.*, 2009).

2.2 Electron microscopy

For scanning electron microscopy (SEM), gill samples were placed in cold 4% glutaraldehyde in 0.1 M phosphate buffer, pH = 7.4, containing 5% sucrose. After an initial 12-h fixation, followed by rinsing in 0.1 M phosphate buffer containing 5% sucrose, the samples were post-fixed for 1 h in 2% osmium tetroxide in 0.1 M phosphate buffer, pH = 7.4, containing 5% sucrose (Glauert, 1974; Khodabandeh *et al.*, 2005b).

For transmission electron microscopy (TEM), gills were fixed in 2.5% glutaraldehyde in 0.1 M sodium cacodylate buffer for 24 h at room temperature, pH = 7.4. They were then rinsed in sodium cacodylate buffer and post-fixed for 1 h in a mixture (v/v) of 2% osmium tetroxide and 0.45 M sodium cacodylate buffer at room temperature. Samples were washed in distilled water and dehydrated in a graded series of ethanol and propylene oxide, then embedded in Spurr's resin. Semi-thin and ultra-thin sections were cut on a Reichert OMU3 ultramicrotome. The first sections were stained with toluidine blue. Ultra-thin sections were contrasted with 2% uranyl acetate in 70% alcohol and lead citrate, and they were observed on a JEOL 1200 EX2 transmission electron microscope at 70 kV (Glauert, 1974; Khodabandeh *et al.*, 2005b; Ghanizadeh Kazerouni and Khodabandeh, 2010).

3 RESULTS

During the course of the experiment, no mortality was observed in all experimental groups. Gill histological micrographs of the control group showed that the gill was made up of filaments arranged in double rows and the lamellae arise from these filaments (Fig. 1A). The lamellae are lined by squamous epithelium called pavement cells (Fig. 1B). Below the squamous epithelium lamellar blood sinuses separated by pillar cells are shown (Fig. 1B). Between the lamellae, the filament was lined by a thick stratified epithelium. This region contains chloride cells (Fig. 1B).

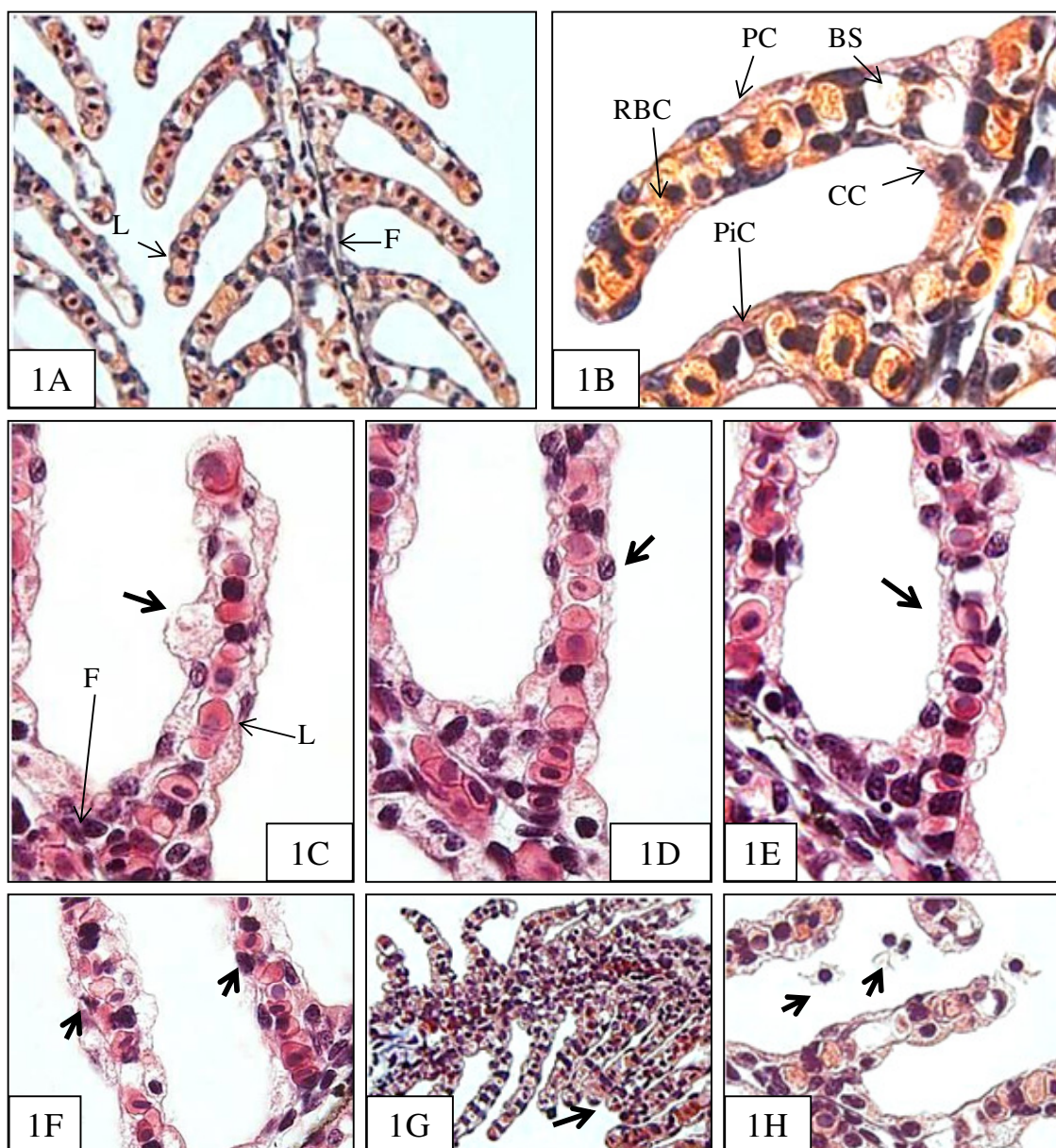

Fig. 1 Histology of *A. persicus* gill in control (A,B) and mercuric chloride-contaminated groups (C–H). Filament and lamellae (A); cellular structure of the filament and lamellae (B). Hypertrophy of the epithelial cell in lamellae (C: black arrow); wrinkling of the epithelium (D,E: black arrows); epithelial hyperplasia and epithelial necrosis without blood emerging (F: black arrows); lamellae fusion (G); necrosis in epithelium with blood emerging (H). BS: blood sinuses; CC: chloride cell; F: filament; L: lamellae; PC: pavement cell; PiC: pillar cell; RBC: red blood cell.

In the HgCl_2 -contaminated fish gills, the epithelium of lamellae showed some histopathological changes. The most important of these was hypotrophy of some epithelial cells in

lamellae (Fig. 1C) and wrinkling of the lamellar epithelium (Fig. 1D,E). Also, histopathological lesions such as lamellae fusion and lamellae surface hyperplasia were observed (Fig. 1F–H).

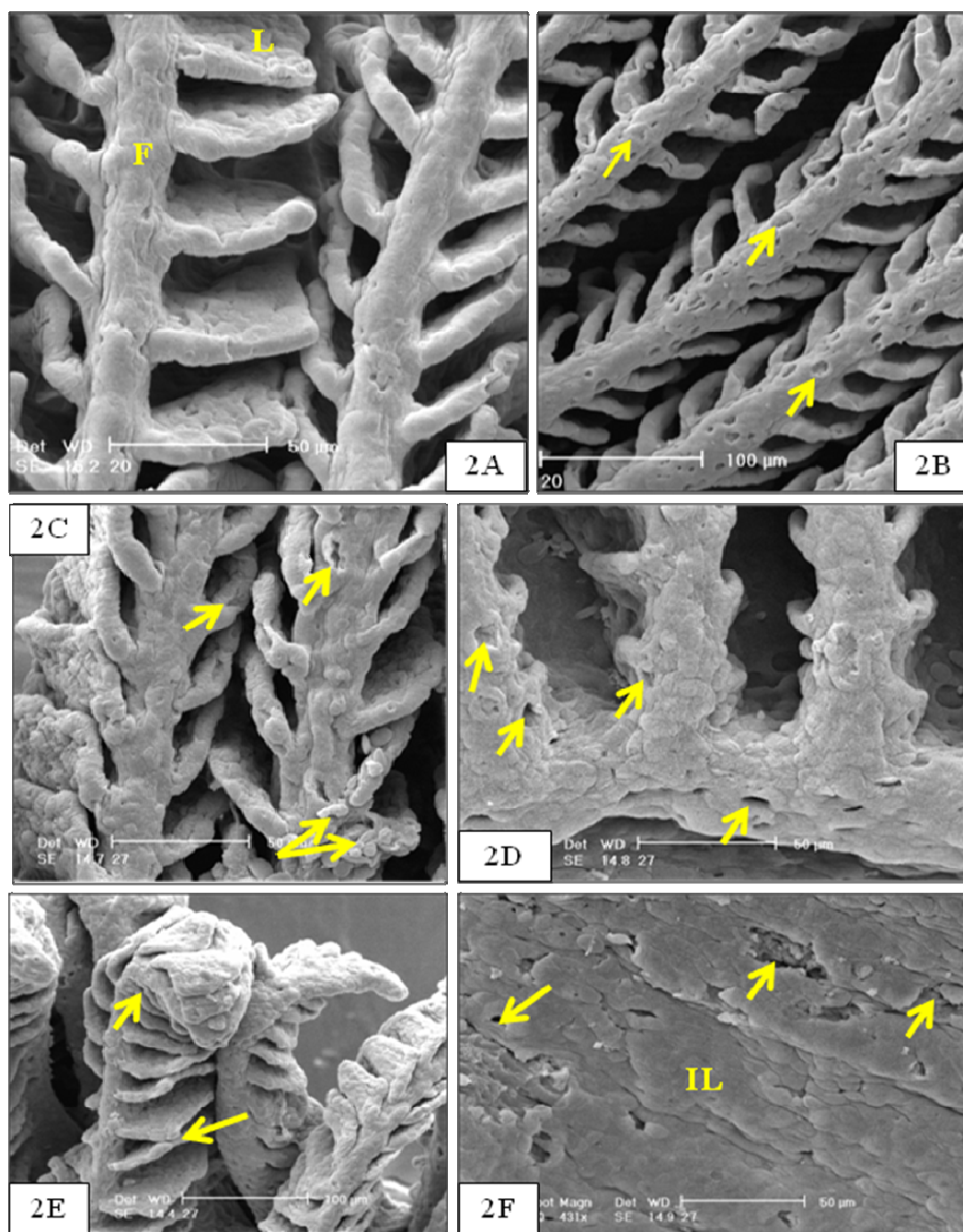

Fig. 2 Gill scanning electron micrographs of *A. persicus* in the control group (A) and in the mercuric chloride-contaminated group (B–F). Filament and lamellae (A); epithelial necrosis with and without blood emerging (B,D: arrows); wrinkling of the lamellar epithelium (E: arrows); epithelium necrosis in interlamellar region (F: arrows). F: filament ; L: lamellae; IL: interlamellar region.

Scanning electron micrographs also showed occasional necrosis in some regions of the filament, both with blood emerging and with no bleeding (Fig. 2C–F). These injuries were well observed in interlamellar regions of the

filament (Fig. 2F). With regard to histological observations, the wrinkling of the lamellar epithelium was clearly observed through scanning electron micrographs (Fig. 2C–F).

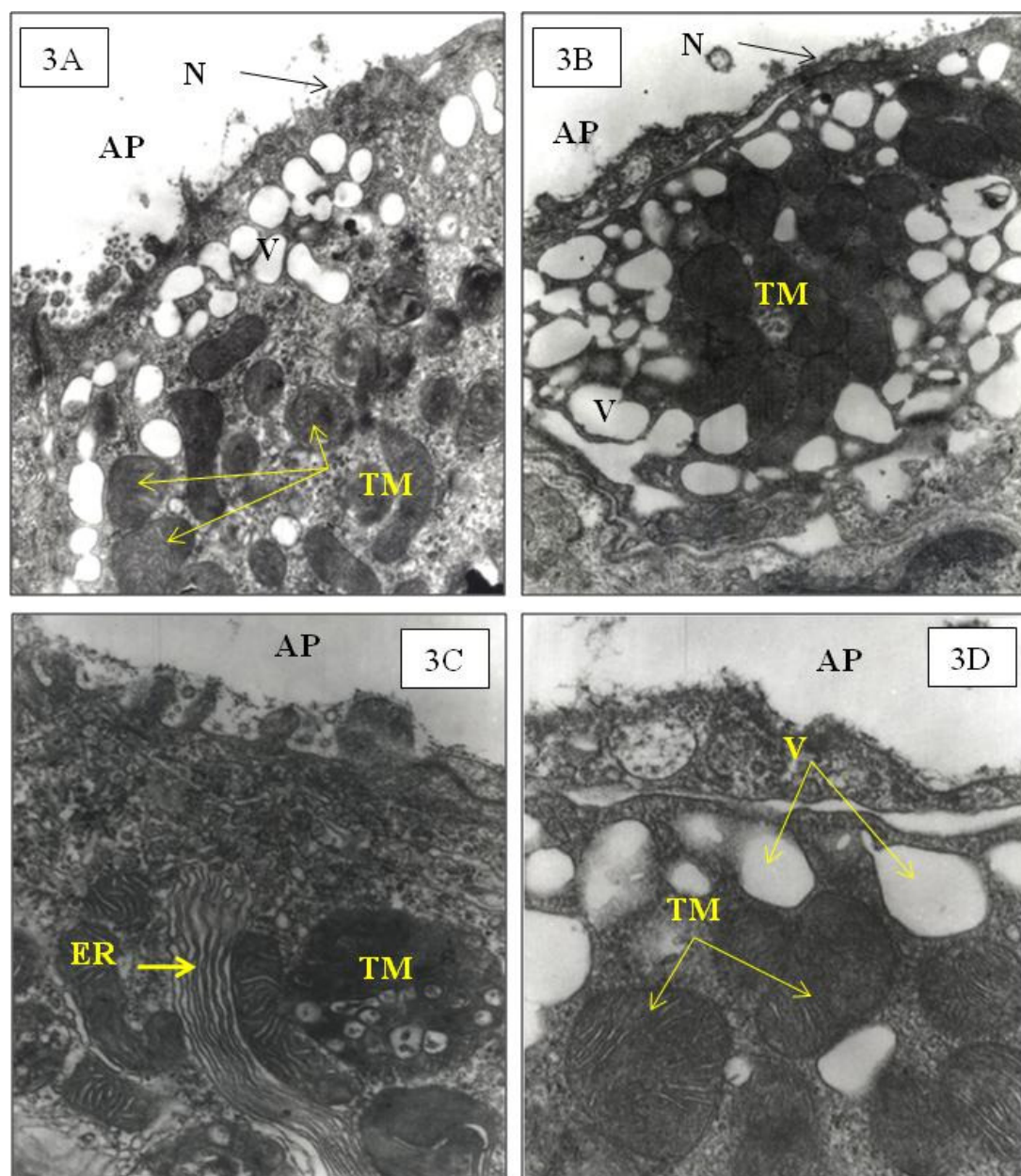

Fig. 3 Transmission electron micrographs of the gill cells in the mercuric chloride-contaminated group (*A. persicus*). Numerous apical vesicles in chloride cell, partial necrosis of the apical part of the cell (A,B). Swelling of the mitochondrion and necrosis in endoplasmic reticulum of the chloride cells (C,D). AP: apical; N: necrosis; TM: turgid mitochondria; V: vesicle; ER: endoplasmic reticulum.

Transmission electron micrographs also showed some intercellular disorders in gill epithelial cells of the Persian sturgeon fry (Fig. 3A, D). Increase in apical vesicles of the chloride cells (high activity of transportation between cells and the surrounding environment) and necrosis in

apical surfaces of some chloride cells were some observed alterations (Fig. 3A, B). Swelling and necrosis of the chloride cell mitochondrion and endoplasmic reticulum also were some of the other cellular disorders observed through TEM, in HgCl_2 -exposed fish gills (Fig. 3C, D).

4 DISCUSSION

In the present work we studied some histological damage in *A. persicus* gills such as tissue necrosis, chloride cells hypertrophy and emergence of blood.

Severe gill damage of fish exposed to high levels of water-borne organic and inorganic Hg was previously described by Handy and Penrice (1993) and Oliveira Ribeiro *et al.* (1996). In addition, Gregory *et al.* (2002) reported the effects of dissolved mercury on the gills of mollusca (*Perna perna*), reinforcing the physiological importance of this respiratory structure to aquatic organisms and its vulnerability to dissolved toxicants once this organ is in direct and constant contact with the surrounding water. The damage observed in the present work certainly could interfere with the efficiency of gas exchange, as described by Jagoe *et al.* (1996a). According to Jagoe *et al.* (1996b), the effects of sub-lethal and more realistic doses of mercury on fish have not yet been explored in detail, but the authors described the effects of low and moderate doses (75, 150 and 300 nM) of inorganic Hg on the gill physiology of *Micropterus salmoides*. Circulation anomalies and the proliferation of epithelial cells with lamellar fusion or excessive mucus secretion were the most evident consequences to the mosquito fish, *Gambusia hobrooki*, when it was exposed to water-borne inorganic Hg (Jagoe *et al.*, 1996a); the physiological consequence was a decrease of gas exchange. The fusion between the secondary lamellae described for *Trichomycterus zonatus* (Oliveira Ribeiro *et al.*, 2000) under the same experimental conditions as those described in this work, reinforces the need for understanding the interference of chemical and physical conditions with the bioavailability of dissolved inorganic Hg to biological membranes.

Although alterations to these vital organs have been used as a morphological biomarker to assess environmental pollution, many toxicants can be associated with pathological gill events, and it becomes difficult to relate gill

damages to a particular pollutant in a contaminated environment (Takashima and Hibiya, 1995). Alterations described in this work to gills exposed to mercuric chloride are not specific to Hg and may also be observed with some other contaminants or as a chronic response to parasitic or bacterial infections. Gill damage at tissue and cellular levels provides a sensitive but not specific indication of the general quality of water in a contaminated environment. These types of damage seem reversible even at acute dosages and cannot be seen as indicators of long-term chronic exposure.

In present study, lamellar fusion, gill epithelial hyperplasia and epithelial necrosis with blood emergence were some of the effects of exposure to mercuric chloride that may be causes of respiratory and osmoregulatory disorders. These alterations also may play a defensive role against contamination rather than have an irreversible toxic effect. However, these modifications can produce adverse effects on fish health, and may increase their susceptibility to secondary infectious diseases and even death (Hawkins *et al.*, 1984).

Gill chloride cells are the most active cells of the fish gill, and absorb and secrete many ions and electrolytes (Evans *et al.*, 2005). Because of these functions, increase in the apical vesicles of chloride cells of *A. persicus* gills could be a result of an increase of their ion exchange activity. In the present study many of the chloride cells showed high amounts of apical vesicles, which may be responsible for excreting mercuric chloride. Also, in apical surfaces of these cells, the cell membrane was partially necrotic.

Evans (1987) noted that chloride cells were the cells most affected by different environmental pollutants (heavy metals, herbicides, oil pollution, acid rain, etc.), and after exposure to pollutants severe disorders were observed in these cells. These phenomena may be the result of high transport activity of these cells. Results of the present study showed that, like many other species (Baker, 1969;



Gardner and Yevich, 1970; van der Putte and Paert, 1982; Jagoe *et al.*, 1996b; GlobalTox, 1997; Hemalatha and Banerjee, 1997; Oliveira Ribeiro *et al.*, 2000), in *A. persicus* mercuric chloride caused severe damage, mainly in chloride cells, and these effects were due to the ion transport function of chloride cells more than any other gill epithelial cells.

In conclusion, this study confirms that both histopathological and pathomorphological aspects of *A. persicus* gills were affected by exposure to mercury. This phenomenon confirmed those reported in other fish species under a wide range of exposure conditions. Therefore, fish gills are the most significant organs for detection of environmental pollution by mercury components.

5 REFERENCES

- Agusa, T., Kunito, T., Tanabe, Sh., Pourkazemi, M. and Aubrey, G. D. Concentrations of trace elements in muscle of sturgeons in the Caspian Sea. *Mar. Pollut. Bull.* 1994;49:789–800.
- Alazemi, B. M., Lewis, J. W. and Andrews, E. B. Gill damage in the freshwater fish *Gnathonemus petersii* (family Mormyridae) exposed to selected pollutants: an ultrastructural study. *Environ. Technol.* 1996;17:225–238.
- Allen, P., Yoke, S. and Keong, W. M. Acute effects of mercury chloride on intracellular CSH level and mercury distribution in the fish *Oreochromis aureus*. *Bull. Environ. Contam. Toxicol.* 1988;40:178–184.
- Baker, S. Histological and electron microscopical observation on copper poisoning in the winter flounder (*Pseudopleuronectes americanus*). *J. Fish Res. Board Can.* 1969;26:2785–2793.
- Beckvar, N., Field, J., Salazar, S. and Hoff, R. Contaminants in Aquatic Habitats at Hazardous Waste Sites: Mercury. NOAA Technical Memorandum NOS ORCA 100. 1996, Hazardous Materials Response and Assessment Division, National Oceanic and Atmospheric Admin., 74 pp.
- Dezfuli, B. S., Simoni, E., Giari, L. and Manera, M. Effects of experimental terbuthylazine exposure on the cells of *Dicentrarchus labrax* (L.). *Chemosphere* 2006;64:1684–1694.
- Evans, D. H. The fish gill: site of action and model for toxic effects of environmental pollutants. *Environ. Health Perspec.* 1987;71:47–58.
- Evans, D. H., Piermarini, P. M. and Choe, K. P. The multifunctional fish gill: dominant site of gas exchange, osmoregulation, acid-base regulation and excretion of nitrogenous waste. *Physiol. Rev.* 2005;85:97–177.
- Gardner, G. R. and Yevich, P. P. Histological and haematological responses of an estuarine teleost to cadmium. *J. Fish Res. Board Can.* 1970;27:2185–2196.
- Giari, L., Manera, M., Simoni, E. and Dezfuli, B. S. Cellular alterations in different organs of European sea bass *Dicentrarchus labrax* (L.) exposed to cadmium. *Chemosphere* 2007;67:1171–1181.
- Glauret, M. A. Practical Methods in Electron Microscopy. Vol. 3. 1974, North Holland Publishing, 353 pp.
- GlobalTox, A. Technical evaluation of histopathology as an environmental monitoring tool for the mining industry in Canada. Report prepared for Aquatic Effects Technology Evaluation (AETE) Program, Ottawa. 1997, Natural Resources Canada by Global Tox International Consultants Inc. 153 pp.
- Gregory, M. A., Marshall, D. J., George, R. C., Anandraj, A. and McClurg T.P. Correlations between metal uptake in the soft tissue of *Perna perna* and gill filament pathology after exposure to mercury. *Mar. Pollut. Bull.* 2002;45:114–125.
- Handy, R. D. and Penrice, W. S. The influence of high oral doses of mercuric chloride on organ toxicant concentrations and histopathology in rainbow trout, *Oncorhynchus mykiss*. *Comp. Biochem. Physiol.* 1993;106:717–724.
- Hawkins, W. E., Overstreet, R. M. and Provancha, M. J. 1984. Effects of space shuttle exhaust plumes on gills of some estuarine fishes: a light and electron microscopic study. *Gulf Res. Rep.* 1984;7:297–309.

- Heath, A. C. 1995. Water Pollution and Fish Physiology. 2nd edn. Lewis pp. 369–403.
- Hemalatha. S. and Banerjee, T. K. Histopathological analysis of acute toxicity of zinc chloride on the respiratory organs of airbreathing catfish, *Heteropneustes saccobranchus fossilis* (Bloch). Veter. Arch. 1997;67:11–24.
- Jagoe. C. H., Faivre. A. and Newman, M. C. Morphological and morphometric changes in the gills of Mosquitofish (*Gambusia holbrooki*) after exposure to mercury (II). Aquat. Toxicol. 1996;34:163–183.
- Jagoe, D. H., Shaw-Allen, P. L. and Brundage, S. Gill Na^+ , K^+ -ATPase activity in Largemouth bass *Micropterus salmoides* from three reservoirs with different levels of mercury contamination. Aquat. Toxicol. 1996;36:161–176.
- Jiraungkooreskul, W., Upatham, E. S., Kruatrachue, M., Sahaphong, S., Vichasri-Grams, S. and Pokethitiyook, P. Biochemical and histopathological effects of glyphosate herbicide on Nile tilapia (*Oreochromis niloticus*). Environ. Toxicol. 2003;18: 260–267.
- Khodabandeh, S., Kutnik, M., Aujoulat, F., Charmatier, G. and Charmantier-Daures M. Ontogeny of the antennal glands in the crayfish *Astacus leptodactylus* (Crustacea, Decapoda). Immunolocalization of Na^+ , K^+ -ATPase. Cell Tissue Res. 2005;319:167–174.
- Khodabandeh, S., Charmantier, G. and Charmantier-Daures, M. Ultrastructural studies and Na^+ , K^+ -ATPase immunolocalization of the lobster *Homarus gammarus* (Crustacea, Decapoda). J. Histochem. Cytochem. 2005;53:1203–1214.
- Khodabandeh, S., Khoshnood, Z. and Mosafer Khorjistan, S. Immunolocalization of Na^+ , K^+ -ATPase rich cells in the gill and urinary system of Persian sturgeon, *Acipenser persicus* fry. Aqua Res. 2009;1–40, 329–336.
- Khodabandeh, S., Shahriari Moghadam, M. and Abtahi, B. Changes in chloride cell abundance, Na^+ , K^+ -ATPase immunolocalization and activity in the gills of Golden Grey Mullet, *Liza aurata*, fry during adaptation to different salinities, Yakhteh Med. J. 2009;11:49–54.
- Ghanizadeh Kazerouni, E. and Khodabandeh, S. Effects of ultraviolet radiation on skin structure and ultrastructure in Caspian Sea salmon, *Salmo trutta caspica*, during alevin stage. Toxicol. Environ. Chem. 2010;92:903–914.
- Kirk, R. S. and Lewis, J. W. An evaluation of pollutant induced changes in the gills of rainbow trout using scanning electron microscopy. Environ. Technol. 1993;14:577–585.
- Mallatt, J. Fish gill structural changes induced by toxicants and other irritants: a statistical review. Can. J. Fish Aquat. Sci. 1985;42:630–648.
- Mortoja, R. and Mortoja - Pierson, M. Initiation aux techniques de l'histologie animale. 1967, Animale Masson Editeurs, Paris, 345 pp.
- Oliveira Ribeiro, C. A. and Torres, R. F. Acute effects evaluation of inorganic mercury on epidermis of *Trichomycterus brasiliensis*. Ecotoxicol. Environ. Saf. 1995;32:260–266.
- Oliveira Ribeiro, C. A., Fanta, E., Turcatti, N. M., Cardoso, R. J. and Carvalho, C. S. Lethal effects of inorganic mercury on cells and tissues of *Trichomycterus brasiliensis* (Pisces, Siluroidei). Biocell 1996;20:171–178.
- Oliveira Ribeiro, C. A., Pelletier, E., Pfeiffer, W. C. and Rouleau, C. Comparative gill damages and bioaccumulation of inorganic mercury on tropical and Nordic fish. Environ. Res. 2000;83:286–292.
- Oliveira Ribeiro, C. A., Belger, L., Pelletier, É. and Rouleau, C. Histopathological evidence of inorganic mercury and methyl mercury toxicity in the Arctic charr (*Salvelinus alpinus*). Environ. Res. 2002;90:217–225.
- Pawert, M., Müller, E. and Triebkorn, R. Ultrastructural changes in fish gills as biomarker to assess small stream pollution. Tissue Cell 1998;30:617–626.
- Rainbow, P. S. The biology of heavy metals in the sea. Int. J. Environ. Stud. 1985;25:195–211.
- Roncero, V., Vicente, J. A., Redondo, E., Gazquez, A. and Duran, E. Experimental lead nitrate poisoning: microscopic and ultrastructural study of the gills of tench (*Tinca tinca*, L.). Environ. Health Pespect. 1990;89:137–144.



- Samson, J. C. and Shenker, J. The teratogenic effects of methyl mercury on early development of the zebrafish, *Danio rerio*. *Aqua Toxicol.* 2000;48:343–354.
- Schindler, P. W. The regulation of heavy metals in natural aquatic systems. In: Vernet, JP, editor. *Heavy Metals in the Environment*. 1991, Elsevier, pp. 95–123.
- Skak, C. and Baatrup, E. Quantitative and histochemical demonstration of mercury deposits in the inner ear of trout, *Salmo trutta*, exposed to dietary methyl mercury and dissolved mercuric chloride. *Aquat. Toxicol.* 1993;25:55–70.
- Stinson, C. M. and Mallat, J. Branchial ion fluxes and toxicant extraction efficiency in lamprey (*Petromyzon marinus*) exposed to methyl mercury. *Aquat. Toxicol.* 1989;15:237–252.
- Takashima, F. and Hibiya, T. *An Atlas of Fish Histology. Normal and Pathological Features*. 1995, Kodansha.
- The, S. J., Clark, S. L., Brown, C. L., Luoma, S. N. and Hinton, D. E. Enzymatic and histopathologic biomarkers as indicators of contaminant exposure and effect in Asian clam (*Potamocorbula amurensis*). *Biomarkers* 1999;4:497–508.
- Thophon, S., Kruatrache, M., Upatham, E. S., Pokethitiyook, P., Sahaphong, S. and Jaritkhuan, S. Histopathological alterations of white seabass *Lates calcarifer*, in acute and subchronic cadmium exposure. *Environ. Pollut.* 2003;121:307–320.
- Tkatcheva, V., Holopainen, I. J., Hyvärinen, H., Ryzhkov, L.P. and Kukkonen, J. Toxic effects of mining effluents on fish gills in a subarctic lake system in north-west Russia. *Ecotoxicol. Environ. Saf.* 2004;57:278–289.
- Van der Putte, I. and Paert, P. Oxygen and chromium transfer in perfused gills of rainbow trout (*Salmo gairdneri*) exposed to hexavalent chromium at two different pH levels. *Aquat. Toxicol.* 1982;2:31–45.

بررسی اثرات هیستوپاتولوژیک و پاتومورفولوژیک کلرید جیوه بر آبشش بچه تاسماهی ایرانی

Acipenser persicus

زهرآ خوشنود، صابر خدابنده، محسن شهریاری مقدم و سعیده مسافر خورجستان

چکیده اثرات هیستوپاتولوژیک و پاتومورفولوژیک کلرید جیوه (۱۵ ppb) بر آبشش بچه تاسماهی ایرانی با مشاهدات میکروسکوپ نوری و الکترونی انجام شد. ماهیانی که به مدت ۴۸ ساعت در مواجهه با کلرید جیوه قرار داشتند در اپی تلیوم تیغه‌های آبششی برخی از سلول‌ها دچار هایپرتروفی شده بودند. اپیتلیوم هم‌چنین حالتی شبیه به چروکیدگی از خود نشان داد. اتصال تیغه‌های آبششی، هایپرپلازی سلول‌های اپی تلیومی و تخریب موضعی بافت که در مواردی منجر به پاره شدن کامل اپی تلیوم و خروج خون از رگ‌ها شده بود؛ از دیگر عوارض هیستوپاتولوژیک مشاهده شده در این تیمار بود. مشاهدات میکروسکوپ الکترونی نگاره نشان داد در اپی تلیوم رشته‌های آبششی در ناحیه بین تیغه‌های آبششی تخریب اپیتلیوم ایجاد شده است هم‌چنین در اپی تلیوم لاملاها، چروکیدگی نیز دیده شد. علاوه بر این، افزایش تعداد وزیکول‌ها در بخش رأسی سلول‌های کلراید، تخریب بخش راسی برخی از سلول‌های کلراید و هایپرتروفی و تخریب میتوکندری‌ها و شبکه آندوپلاسمی سلول‌های کلراید در مشاهدات میکروسکوپ الکترونی گذاره دیده شدند. بررسی نتایج نشان می‌دهد که بافت آبشش بچه تاسماهی ایرانی نسبت به مقادیر بسیار کم جیوه غیرآلی (۱۵ ppb) حساسیت بالایی را از خود نشان می‌دهد و آلودگی به فلزات سنگین می‌تواند اثرات نامطلوبی بر سلامت بچه تاسماهیان ایرانی به عنوان یکی از گونه‌های اقتصادی مهم و در معرض خطر دریای خزر داشته باشد.

کلمات کلیدی: *Acipenser persicus*، آبشش، تاسماهی ایرانی، هیستوپاتولوژی، کلرید جیوه، پاتومورفولوژی